




Multimodal anatomy of the human forniceal commissure

Kevin Akeret¹, Stephanie J. Forkel ^{2,3,4,5}, Raphael M. Buzzi ⁶, Flavio Vasella¹, Irmgard Amrein^{7,8}, Giovanni Colacicco⁷, Carlo Serra¹ & Niklaus Krayenbühl ^{1,9}✉

Ambiguity surrounds the existence and morphology of the human forniceal commissure. We combine advanced in-vivo tractography, multidirectional ex-vivo fiber dissection, and multiplanar histological analysis to characterize this structure's anatomy. Across all 178 subjects, in-vivo fiber dissection based on the Human Connectome Project 7 T MRI data identifies no interhemispheric connections between the crura fornicis. Multidirectional ex-vivo fiber dissection under the operating microscope demonstrates the psalterium as a thin soft-tissue membrane spanning between the right and left crus fornicis, but exposes no commissural fibers. Multiplanar histological analysis with myelin and Bielchowsky silver staining, however, visualizes delicate cruciform fibers extending between the crura fornicis, enclosed by connective tissue, the psalterium. The human forniceal commissure is therefore much more delicate than previously described and presented in anatomical textbooks. This finding is consistent with the observed phylogenetic trend of a reduction of the forniceal commissure in non-human primates compared to non-primate eutherian mammals.

¹Department of Neurosurgery, Clinical Neuroscience Center, University Hospital Zurich and University of Zurich, Zurich, Switzerland. ²Brain Connectivity and Behaviour Laboratory, Sorbonne Universities, Paris, France. ³Donders Centre for Cognition, Radboud University, Thomas van Aquinostraat 4, 6525 GD Nijmegen, the Netherlands. ⁴Centre for Neuroimaging Sciences, Department of Neuroimaging, Institute of Psychiatry, Psychology and Neuroscience, King's College London, London, UK. ⁵Departments of Neurosurgery, Technical University of Munich School of Medicine, Munich, Germany. ⁶Division of Internal Medicine, University Hospital Zurich and University of Zurich, Zurich, Switzerland. ⁷Institute of Anatomy, University of Zurich, Zurich, Switzerland. ⁸Department of Health Sciences and Technology, ETH, Zurich, Switzerland. ⁹Division of Pediatric Neurosurgery, University Children's Hospital, Zurich, Switzerland. ✉email: niklaus.krayenbuehl@kispi.uzh.ch

Interhemispheric white matter circuits transverse the hemispheric midline and connect homotopic brain regions. Amongst these interhemispheric connections, the corpus callosum is the most prominent neopallial commissure in the human brain. Phylogenetically older commissures common to all vertebrates—the anterior commissure, ventral hippocampal, and fornical (dorsal hippocampal) commissure—demonstrate a disproportionate reduction in primates^{1–5}. While the anatomy and functions of the first two have been well described in the human brain^{1,3–5}, the existence, morphology, and function of a fornical commissure remains elusive.

The first anatomical descriptions of the fornical commissure as a triangular subsplenial structure date back to macroscopic studies in monotremata and marsupialia in the late 19th century^{6,7}. The fornical commissure was first referred to as (dorsal) psalterium or David's lyra, given its macroscopic similarity to the psalter, a zither-like instrument^{6,7}. Subsequent terms included the dorsal hippocampal commissure⁸ – in contrast to the ventral hippocampal commissure – the fornix transversus⁸, fornical commissure⁹, or the interammonic commissure¹⁰.

The first demonstration of the fornical commissure in non-human primates (NHP) using silver impregnation methods emphasized the relative paucity of these fibers compared to non-primate eutherian mammals^{11–20}. The striking reduction in its magnitude was confirmed during extensive investigations of the commissural connections of the hippocampal formation in macaques using axonal tracing^{21–23}. These tracer studies showed that the fibers of the NHP fornical commissure did not originate in the hippocampal formation proper but in parahippocampal areas: the periallocortical presubiculum and entorhinal cortex, as well as – albeit to a lesser extent – the isocortical and proisocortical areas of the posterior parahippocampal gyrus^{21–23}.

In 1993, Gloor et al. published a comprehensive histological description of the hippocampal commissural system in humans². While there was no significant remnant of the ventral hippocampal commissure, the dorsal hippocampal commissure (i.e., fornical commissure) was described as a voluminous structure with a midline thickness corresponding to approximately one-fourth of the splenium². This description of the fornical commissure in humans distinctly exceeded that in NHP and thus contradicts the overall phylogenetic trend. It also contradicted electrophysiological studies, that implied the non-existence of a direct inter-hippocampal commissural connection in the human brain^{24–26}. To the best of our knowledge, the study of Gloor et al. constitutes the only histological study of the human fornical commissure to date². More recent studies using ex vivo fiber dissection^{27–30} and in vivo tractography^{30–37} provided conflicting results regarding the existence and morphology of a fornical commissure in the human brain.

In this multimodal anatomical study, we characterized the morphology of the human fornical commissure by combining advanced in vivo tractography, multidirectional ex vivo fiber dissection, and multiplanar histological analysis.

Results

In vivo fiber dissection (tractography). We successfully identified and mapped the fornix in all 178 participants (individual dissections are available from <https://neurovault.org/collections/12108>). Figure 1 provides a representative tractography reconstruction of the fornix and its adjacent commissural white matter tracts. We reliably identified the anterior and posterior columns of the fornix enclosing the anterior commissure, the body of the fornix underneath the corpus callosum, and the split of fornix into the crura fornica at the posterior end of the corpus callosum (splenium). The crura arched around the thalami and continued as fimbriae along

the medial temporal lobe to terminate in the hippocampi. Commissural fibers between the crura fornica were, however, not evident. Figure 2 shows the fornix percentage overlay map. The full map is provided online (<https://neurovault.org/collections/12108/>). There was no evidence of a fornical commissure.

Multidirectional ex vivo fiber dissection. The subsplenial region between the fornical crura, where the fornical commissure would be expected, was approached in a stepwise fashion. Fiber dissection was performed from ventral to dorsal, dorsal to ventral, and from caudal to rostral.

Dissection from ventral to dorsal (Fig. 3): The entorhinal cortex as well as the cortex from the parahippocampal and fusiform gyri was peeled away, and the arcuate fibers were removed to expose the fibers of the parahippocampus and the inferior longitudinal fasciculus (Fig. 3a). The mesencephalon, the thalamus, part of the hypothalamus and the caudate nucleus were removed to expose the columnae, body and crura of the fornices, and the roof of the lateral ventricles (Fig. 3b). To expose the fimbria, the fibers of the parahippocampal gyrus and the inferior longitudinal fasciculus were removed as well as part of the cornu ammonis and the ependyma of the floor of the atrium and temporal horn (Fig. 3c). The fornix was then dissected from the dorsal end of the fimbria along the crus towards the body (Fig. 3d). By the end of the dissection the body of the corpus callosum was exposed (Fig. 3e). We were able to identify the psalterium as a thin soft tissue membrane spanning between the right and left crus fornica in all specimens. It was limited rostrally by the merging bodies of the fornix, rostro-dorsally by the septum pellucidum, dorso-caudally it attached to the splenium of the corpus callosum and ventrally it abutted the velum interpositum. We were, however, unable to identify any crossing fibers between the crura fornica.

Dissection from dorsal to ventral (Fig. 4): Both hemispheres were cut down to the level of the corpus callosum, exposing the supracommissural hippocampus. The callosal fibers were removed layer by layer until the ventricles, the septum pellucidum, and the crus fornica were shining through. On one side the ventricle was opened to identify the caudate nucleus, the choroid plexus, and crus and body of the fornix. The removal of the remaining callosal fibers was performed and the underlying psalterium dissected without identification of crossing fibers between the fornices.

Dissection from caudal to rostral (Fig. 5a–g): The hemispheres were reduced up to the splenium of the corpus callosum. The splenium was fenestrated to visualize the lateral ventricle, the crus fornica and the psalterium. In the midline, the callosal fibers were separated and elevated from the psalterium. There were no fibers identified crossing from one crus fornica to the other.

Based upon the measurements in nine human specimens (Table 1), the psalterium had a mean length of 1.4 cm (SD 0.40 cm) and a mean width of 2.4 cm (SD 0.51 cm) (Fig. 5).

In summary, the psalterium was visualized in all human brain specimens as a soft tissue membrane that spans between the two crus fornica and is bounded rostrally by the union of the crus fornica to form the body of the fornix, rostro-dorsally by the septum pellucidum, dorso-caudally by the splenium of the corpus callosum, and ventrally by the velum interpositum. It was not possible to identify commissural fibers between the two crura fornica by further dissection of this membrane.

Multiplanar histological analysis. Representative examples of the myelin-stained histological appearance of coronal, sagittal and axial sections through the human splenium and caudal body of the corpus callosum are shown in Fig. 6. Supplementary Fig. 2 demonstrates a comparative study using the same tissue

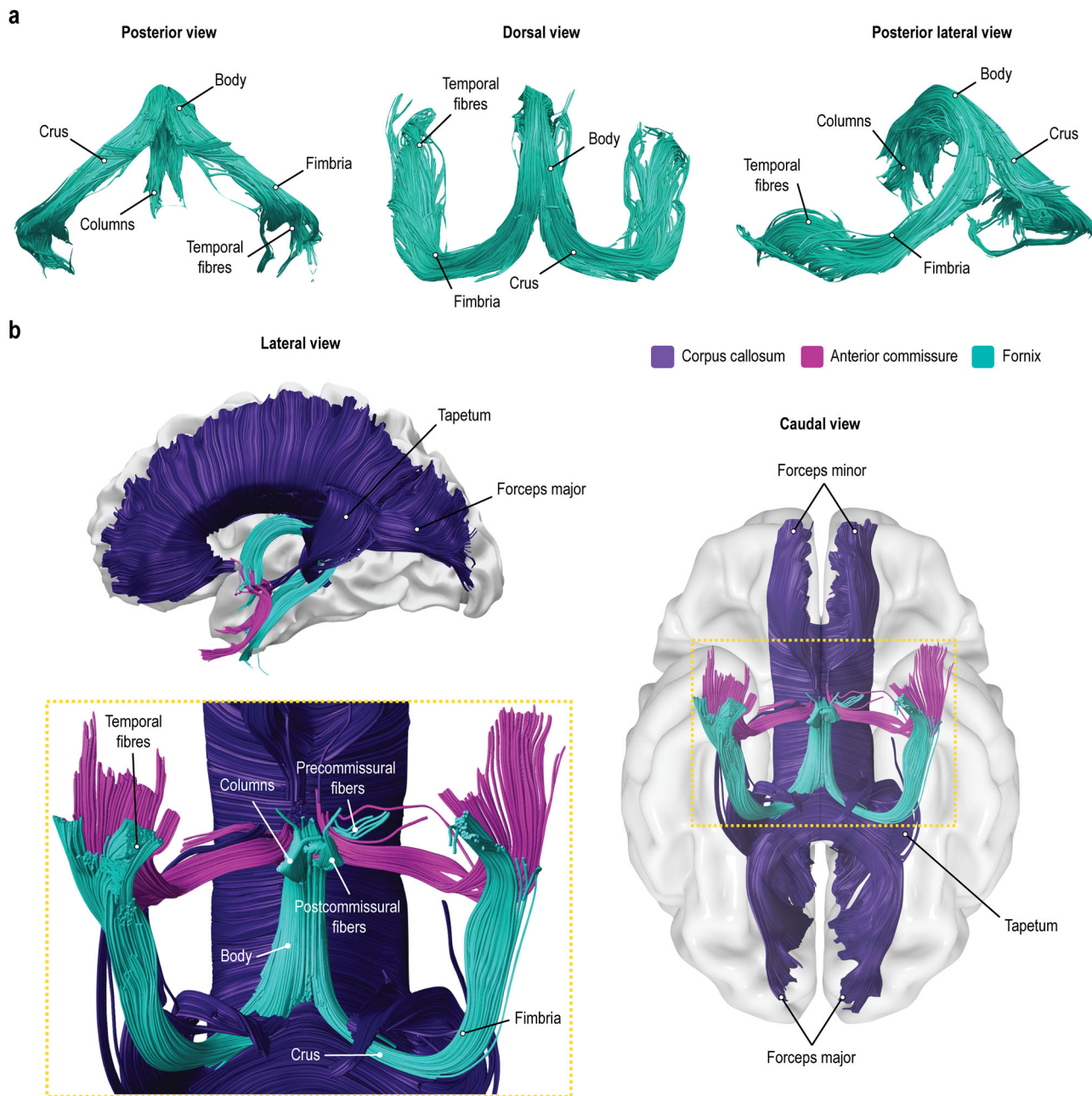

Fig. 1 Commissural connections in relation to the fornix as identified with *In vivo* tractography dissections. Representative tractography streamline reconstruction of the fornix (a) and in relation to the corpus callosum and anterior commissure (b).

preparation and staining method in a sheep brain, in which the fornical commissure is readily identifiable on macroscopic examination. Supplementary Fig. 3 shows representative coronally oriented serial sections through the human brain using the Bielschowsky silver staining technique.

While the fornical (dorsal hippocampal) commissure was evident as a distinct and voluminous white matter tract between the two hippocampi in the sheep brain, in the human brain we identified only a delicate bundle of commissural fibers extending between the crura fornica. While the splenial fibers showed a caudo-convex trajectory and were running in parallel bundles, the interfornical fibers had a net-like configuration. In comparison to a previous histological description of the human fornical commissure², this commissural system was found to be very discreet and of small extent in the rostrocaudal axis. The caudal bulbous expansion of the splenium wrapped around the caudal

contour of the fornical commissure. Rostrally, the fornical commissure formed an increasingly thinner plate fading out where the fornix detached itself from the undersurface of the corpus callosum and came together with the contralateral fornix. The commissural fibers were enclosed by connective tissue, which also formed the boundary to the splenium of the corpus callosum in the midline and the fibers of the forceps major laterally, corresponding to the macroscopically identified psalterium. Ventrally, the connective tissue was covered by pia mater, continuous with the pia mater of the fornices. Rostro-dorsally, the connective tissue layer merged into the septum pellucidum.

Discussion

The multimodal anatomical approaches of this study indicate that the human fornical commissure is much more delicate than

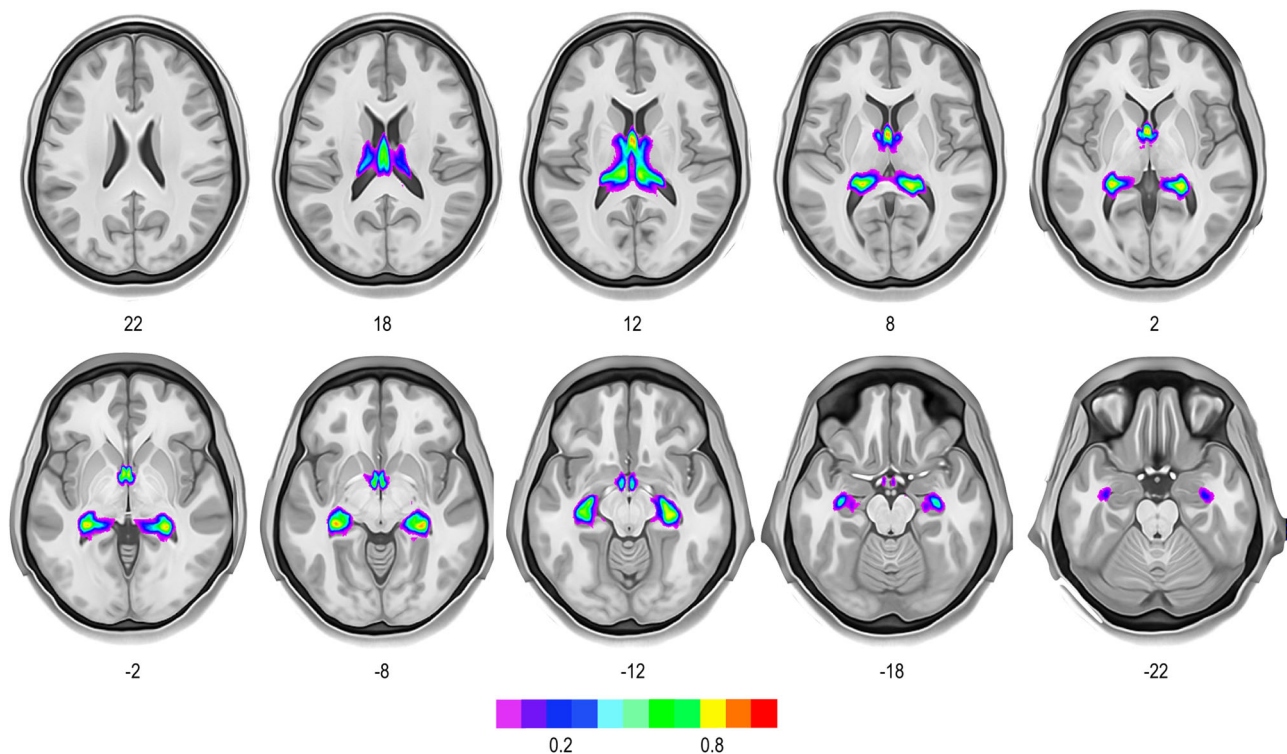

Fig. 2 Percentage overlay map of the fornix for all 178 participants from the Human Connectome Project 7 T dataset. The full percentage overlay map of the fornices is available online (<https://neurovault.org/collections/12108/>).

previously described and presented in anatomical textbooks. This finding is consistent with the observed phylogenetic trend of a reduction of the fornical commissure in NHP compared to non-primate eutherian mammals. This anatomical redimensionalization of the fornical commissure permits a critical reinterpretation of previous studies and serves to tailor future investigations on the morphology, function, and pathophysiological role of this structure.

Virtual fiber dissection based on 7 Tesla diffusion-weighted imaging dataset of 178 participants did not identify interhemispheric connections between the crura fornices. Previous tractography literature has been inconclusive about the visualization of a fornical commissure: while some studies of the fornices did not describe commissural fibers^{30,32–34}, others did describe a fornical commissure^{31,35,37,38}. Considering the spatial proximity between fibers of the splenium and the fornical commissure, as histologically demonstrated in our study, there is a risk of misattributing splenial fibers as fibers of the fornical commissure in tractography studies. The tractographic phenotype of the fornical commissure in studies achieving putative detection^{31,35,37,38}, resembles the visual appearance of rostrocaudal splenial fibers, but not that of histologically detected fornical commissure fibers in our study. The absence of evidence in our study, however, might not be the evidence of absence. Previous reports indicated that fibers crossing the hemispheric midline have a different diameter³⁹. In this case, the algorithm might not be able to trace commissural connections accurately. While the Human Connectome Project 7 Tesla data is a high-field high-resolution dataset offering high quality *in vivo* data (1 mm) for studying connective anatomy in the living human brain, future studies might benefit from using submillimeter resolution datasets.

Our stepwise dissections of nine previously frozen, formalin-fixed human brains under the operating microscope showed a fine triangular soft tissue membrane between the fornical crura, but no clear commissural fibers. The soft tissue membrane, which

we identified in all specimens, was consistent with previous descriptions of the psalterium²⁹. There is only a small number of fiber dissection studies specific to this anatomical region: no fibers suspicious of a fornical commissure were identified by Shah et al. of 2012²⁷, Destrieux et al. 2013²⁸, and Güngör et al. 2017³⁰. However, Tubbs et al. visualized the psalterium in twenty specimens, and in some cases dissected individual fine fiber-like bundles within the psalterium, which were designated as fornical commissure²⁹. We were not able to identify such fibers during the dissection under the operating microscope. While fiber dissection under the operating microscope after brain preparation following a modified Klingler technique appears to be suitable for identifying larger and parallel fiber tracts^{40–43}, it might be less applicable to fine and cruciform fibers as is the case for the fornical commissure. This may explain why we were unable to identify distinct commissural fiber tracts in the psalterium through *ex vivo* fiber dissection.

The microscopic anatomy of the fornical commissure has been subject to extensive studies in NHP: the work of Amaral et al. on the commissural connections of the hippocampal commissure in macaques through the use of anterograde and retrograde labeling techniques revealed a number of differences in their organization compared to previous studies in rodents and lagomorphs²¹. First and foremost, there was an overall reduction in the size of the commissural projections. Second, it was surprising that the hippocampus proper received no commissural input. The most prominent portions of the commissural fibers originated in the presubiculum and terminated in the medial entorhinal area on the opposite side. The entorhinal cortex, in turn, was the origin of homotopic commissural projections with additional minor portions to the contralateral subiculum. Demeter et al. characterized the distinct hippocampal and parahippocampal origins of the fibers of fimbria, fornix, and the fornical commissure in NHP^{22,23}. From their presubicular, entorhinal, and parahippocampal origins, the fibers of the

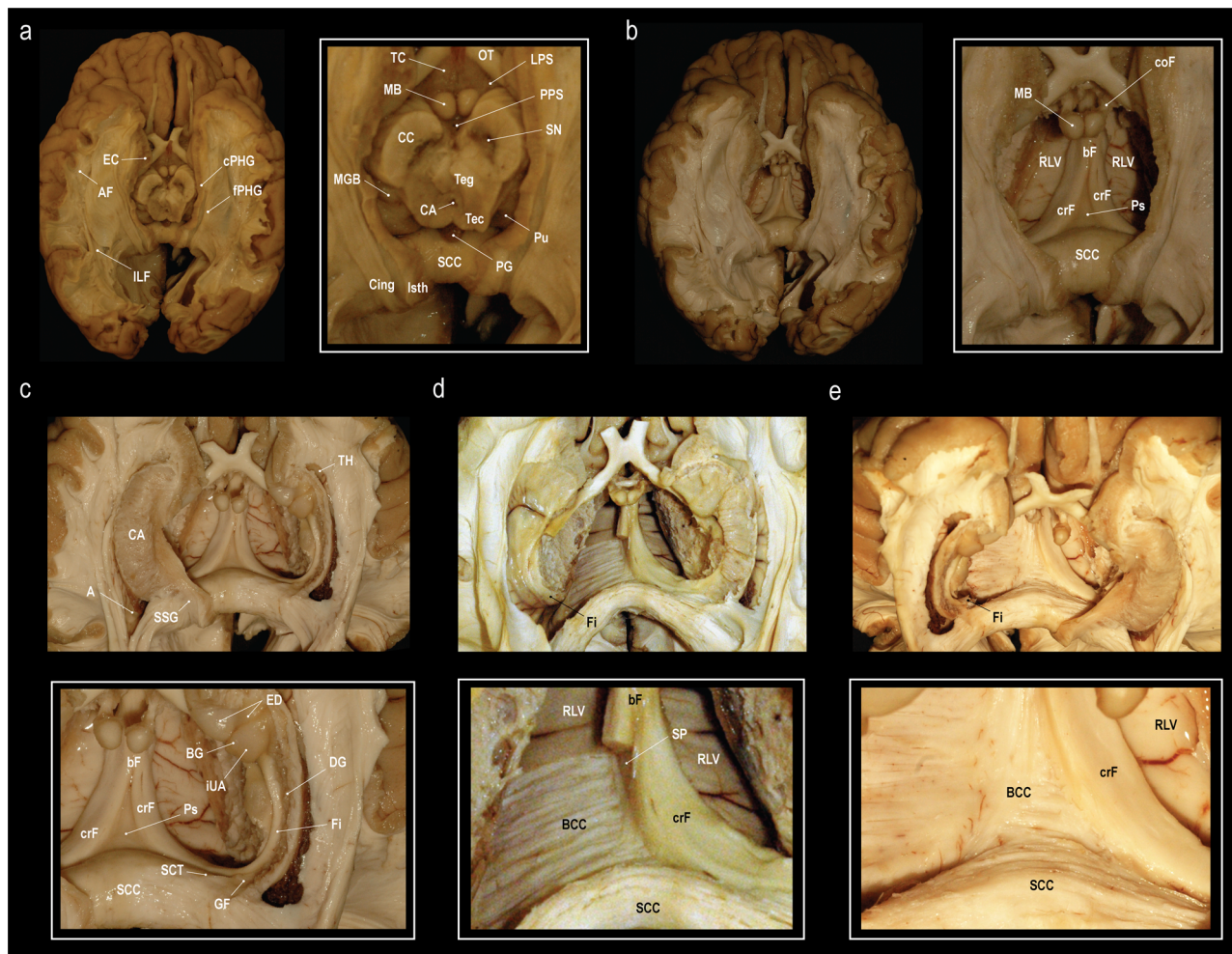

Fig. 3 Fiber dissection from the ventral aspect. Stepwise fiber dissection of the subsplenial region from the ventral towards the dorsal surface of the cerebrum after brain preparation following a modified Klingler technique. **a** Exposure of the inferior longitudinal fasciculus (ILF) and the fibers of the parahippocampal gyrus (fPHG) after removal of the entorhinal cortex (EC), cortex of the parahippocampal (cPHG) and fusiform (lateral to the PHG, not shown) gyri and the underlying arcuate fibers (AF). CA cerebral aqueduct, CC crus cerebri, Cing cingulum, Isth isthmus, LPS lateral perforated substance, MB mammillary body, MGB medial geniculate body, OT optic tract, PG pineal gland, PPS posterior perforated substance, Pu pulvinar, SCC splenium of the corpus callosum, SN substantia nigra, TC tuber cinereum, Tec tectum mesencephali, Teg tegmentum mesencephali. **b** View on the roof of the lateral ventricles (RLV), crus (crF), body (bF) and column (coF) of the fornix, and the psalterium (Ps) after removal of the mesencephalon, thalamus, and parts of the hypothalamus and the caudate nucleus. **c** Exposure of the dentate gyrus (DG), fimbria (Fi), gyrus fasciolaris (GF), the subcallosal trigone (SCT), inferior surface of the uncus apex (iUA), band of Giacomini (BG), and the external digitations of the hippocampal head (ED) after removal of the fibers of the parahippocampal gyrus, inferior longitudinal fasciculus, part of the cornu ammonis (CA) and the ependyma of the floor of the atrium (A) and the temporal horn (TH). **d, e** Dissection of the fornix from the dorsal end of the fimbria (Fi) along the crus (crF) towards the body of the fornix (bF). Dissection of the body of the fornix (bF) reveals the septum pellucidum (SP). No commissural fibers between the fornices were identified. Removal of the ependymal layer of the roof of the lateral ventricle (RLV) exposed the fibers of the body of the corpus callosum (BCC). *Dissections: NK.*

forniceal commissure pass through the alveus – not the fimbria – into the medial (alvear) fornix (contrasted by the lateral (fimbrial) fornix), continue to the undersurface of the crus fornicis, and thence cross along the undersurface of the splenium to the crus fornicis of the opposite side, where they follow the same path in a retrograde sequence. The morphological characteristics of the fibers comprising the forniceal commissure were studied in detail by Lamantia and Rakic in myelin-stained histological sections of primate brains³. In this work, the forniceal commissure was described to be composed of approximately 237,000 predominantly small and medium-sized myelinated axons, representing 0.4% of the telencephalic commissural axons. The fibers of the forniceal commissure could be differentiated morphologically from the fibers of the splenium by their smaller caliber and paler staining properties.

While early anatomical studies in humans contradicted the existence of a distinct forniceal commissure¹⁷, the work of Gloor et al. described a well-defined voluminous tract ventral to the splenium with fibers of smaller caliber and paler staining than those of the splenium². Remarkable in the description by Gloor et al. was in particular the thickness of the tract, corresponding in its greatest extension to about one fourth of the splenium². This surpasses the representation in NHP severalfold and contradicts the expected phylogenetic trend of a decrease in the volume of the forniceal commissures relative to the splenium^{2,3,21–23}. In our multiplanar histological analysis, we reliably detected a subtle connective tissue membrane between the crura fornicis as the microscopic correlate of the psalterium. This membrane encapsulated fine cruciform fiber bundles, likely corresponding to the phylogenetic remnant of the forniceal commissure. In all six

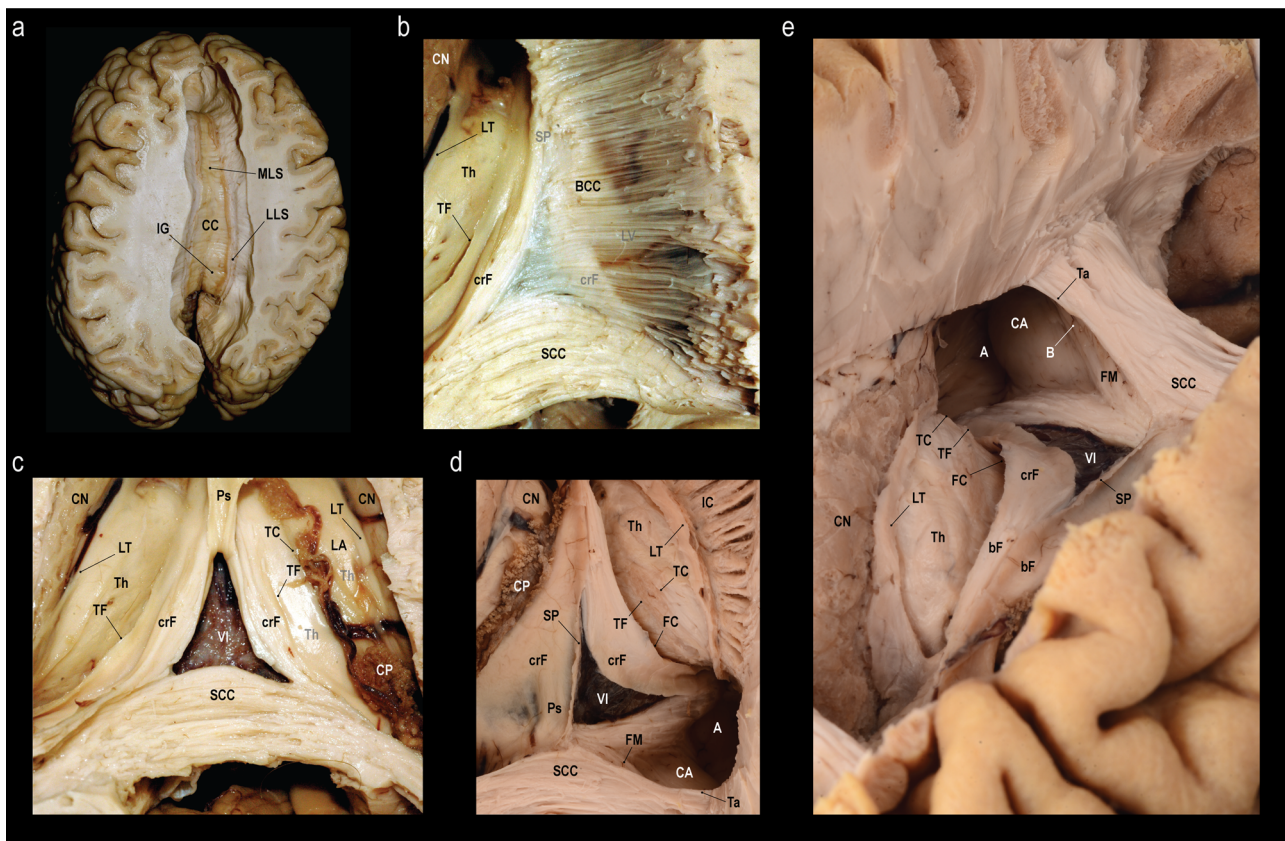

Fig. 4 Fiber dissection from the dorsal aspect. **a** Exposure of the corpus callosum (CC) and the supracommissural hippocampus with its medial longitudinal stria (MLS), lateral longitudinal stria (LLS) and the indusium griseum (IG). **b** Removal of the fibers of the body of the corpus callosum (BCC) until the lateral ventricle (LV), the crus fornix (CF), and the septum pellucidum (SP) were shining through (right). Further dissection of the remaining callosal fibers and removal of the choroid plexus and lamina affixa revealed the taenia fornix (TF), thalamus (Th), lamina terminalis (LT) and the caudate nucleus (CN) (left). **c** Elevation of the psalterium (Ps) without identification of commissural fibers between the crura fornix (CF) revealed the velum interpositum (VI). The choroid plexus (CP) is fixed to the crus fornix via the taenia fornix (TF) and to the lamina affixa (LA) through the taenia choroidea (TC). The thalamus (Th) is shining through the choroid plexus and the lamina affixa. **d** Different specimen, where the SP and Ps was left intact on the left side, but on the right the CP and LA were removed to expose the Th and the choroidal fissure (FC). Dissection of the right CN revealed the underlying fibers of the internal capsule (IC). Stripping of the ependyma in the atrium (A) exposed the fibers of the fornix major (FM). The calcar avis (CA) is formed by the underlying sulcus calcarinus. Starting from the SCC and running over the atrium are the fibers of the tapetum (Ta). **e** Anterior oblique view on the same specimen (before dissection of the CN). The fibers of the FM create the bulb of the posterior horn (B). *Dissections: NK (A-C) and CS (D-E).*

specimens, the fornical commissure appeared much more discreet than described by Gloor et al.², and as usually depicted in anatomical textbooks. The morphology of the structure identified as dorsal hippocampal commissure (i.e., fornical commissure) in the work of Gloor et al.² resembles the appearance of the rostrally turning ventral part of the splenium in our examinations.

There is considerable controversy in the literature not only regarding the morphological characteristics but also concerning the functional and pathophysiological relevance of the fornical commissure^{2,44}.

A detailed understanding of the anatomy of the human fornical commissure, its relationship to the splenium of the corpus callosum, and its physiological radiomorphological appearance is important in the evaluation of commissural dysgenesis. Since the anterior commissure, the corpus callosum, and the fornical commissure develop through the same commissural plate, malformations may often be combined and the popular term callosal agenesis falls short^{29,45}. The fornical commissure was described to be absent in complete callosal agenesis, which embryologically appears reasonable due to the shared commissural plate^{29,45}. In partial agenesis, however, axonal rerouting through preexisting commissural substrates may result in a compensatory prominence

of non-malformed commissures⁴⁶. A compensatory prominent fornical commissure (e.g., isolated callosal agenesis) may be confused with a preserved splenium of the corpus callosum (e.g., isolated splenium in holoprosencephaly)^{29,45}. In patients with cavum septi pellucidi or cavum vergae, the psalterium, and hence also the fornical commissure, was described to be absent, while the corpus callosum appears morphologically normal^{29,47}. However, the multimodal anatomical characterization of the fornical commissure in our study emphasizes that its discreet nature renders it almost impossible to draw definitive conclusions regarding its existence or prominence based on routine MRI or sonographic techniques. Further histological studies are needed to explore the relationship between ventricular development and the morphology of both psalterium and fornical commissure.

Having a precise three-dimensional conception of a structure's anatomy is the prerequisite for targeted and safe surgery. The fornical commissure is of neurosurgical relevance, both as a potential target of ablative procedures and as a possible source of adverse effects in the event of unintended injury²⁹. Transecting the psalterium has been advocated as an essential component of forebrain commissurotomy^{48–51}. While certain authors attribute no or minor relevance to the fornical commissure in mesial

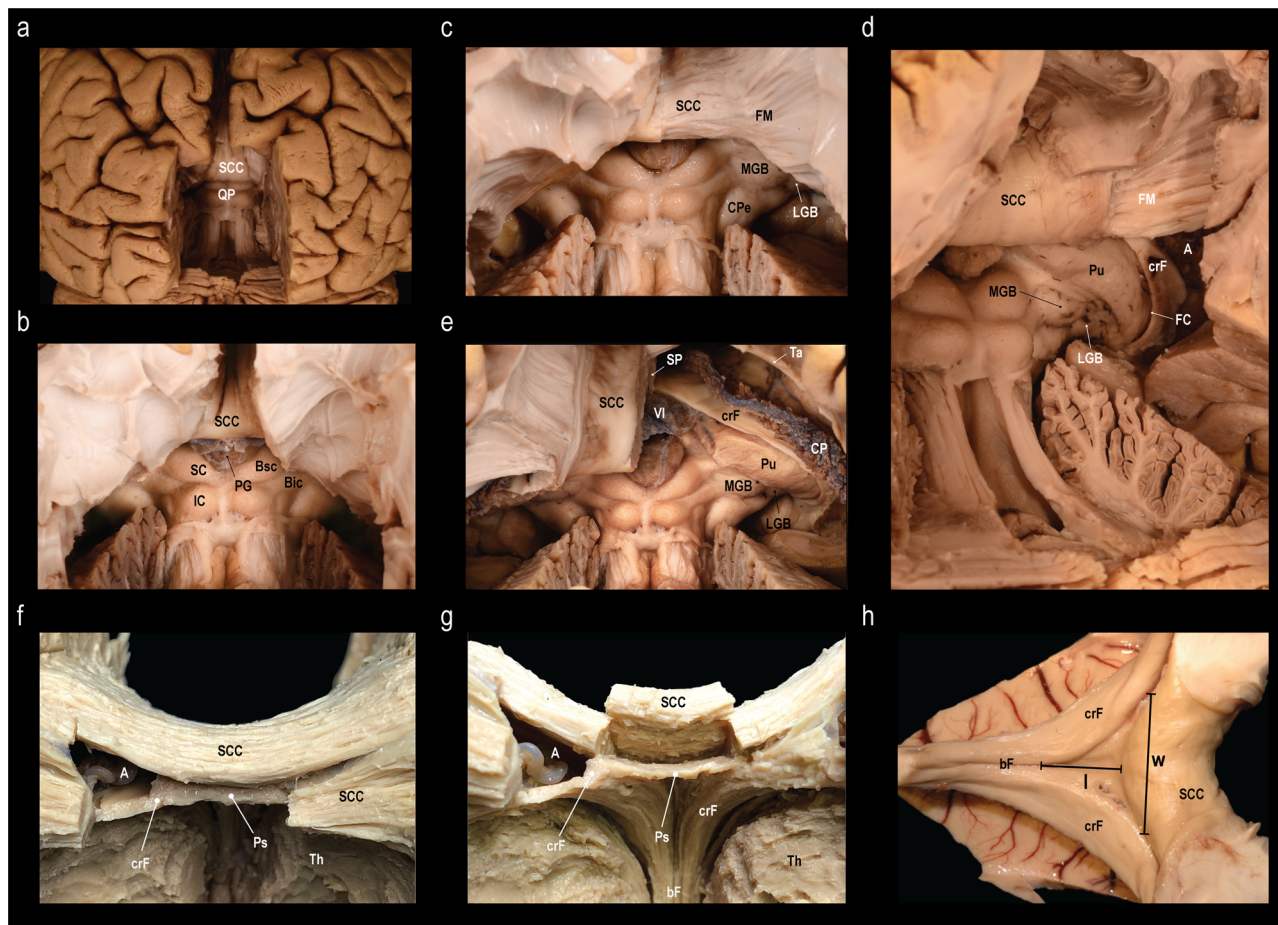

Fig. 5 Fiber dissection from the caudal aspect and morphometry of the psalterium. **a** Exposure of the splenium of the corpus callosum (SCC) and the quadrigeminal plate (QP) after bilateral removal of the medial aspects of the occipital lobes and the cerebellar apex. **b** Closer view on the SCC, the pineal gland (PG), and the superior (SC) and inferior colliculi (IC) with the corresponding brachia (brachium of the superior colliculus, Bsc; brachium of the inferior colliculus; Bic) **c** Dissection of the subcortical fibers of the right isthmus revealed the fibers of the fornix major (FM) as caudo-lateral continuation of the SCC. In addition, the cerebral peduncle (CPe), medial geniculate body (MGB) and lateral geniculate body (LGB) are exposed. **d** Posterior oblique view on the crus fornicis (crF), the choroidal fissure (FC), and the pulvina (Pu) after opening the atrium (A). **e** Midline incision and removal of the right half of the SCC exposes the septum pellucidum (SP), velum interpositum (VI), the tapetum (Ta) passing over the A, the crF, and the choroid plexus (CP). **f** Another specimen after fenestration of the SCC and partial removal of the thalamus (Th) to visualize the A, crF and psalterium (Ps). **g** Separation and elevation of the medial part of the SCC from the Ps. The unification of the crF into the body of the fornix (bf) form the anterior border of the Ps. **h** The length (l) of the Ps was measured from the unification of the crF to form the bf to the SCC. The width (w) of the Ps was defined as the distance between right and left attachment of the crF to the SCC. *Dissections: CS (A-E), KA (F-G), and NK (H).*

Table 1 Morphometry of the psalterium.

Specimen	Length (cm)	Width (cm)
1	2.2	2.9
2	1.4	2.4
3	1.1	2.4
4	0.9	1.9
5	1.7	2.2
6	1.6	3.4
7	1.3	2.2
8	1.1	1.7
9	1.2	2.2

Length and width (compare Fig. 5) of the psalterium in nine human specimens.

temporal lobe epilepsy^{25,26,52–56}, others consider it as one of the most important pathways of contralateral seizure propagation and false lateralization of the ictal onset in extracranial EEG recordings^{2,44,57,58}. Ictal involvement of the fornical commissure

has been associated with the phenomena of pure amnesic seizures and transient epileptic amnesia^{2,44}. However, the specific contribution of transecting the psalterium to the anti-seizure effect of forebrain commissurotomy is still unclear. Since the functional relevance of the fornical commissure remains obscure, it is unknown, which implications unintentional injury has. Memory deficits have been observed in patients after splenial callosotomies, yet it is unclear to what degree the fornical commissure and the splenium, respectively, contributed to these deficits⁵⁹. NHP were shown to suffer from impaired discrimination learning after lesioning the fornical commissure⁶⁰ and a recent study postulated a role of the fornical commissure in human familiarity-based recognition memory³⁷. Based on our macroanatomic fiber dissections and those of other groups^{27–30,61}, however, it can be concluded that intraoperative visualization of the fornical commissure, whether for preservation or ablation, is not a realistic prospect.

This study has several limitations that need to be considered. First, our sample size for the human ex vivo fiber dissection and histological analyses was relatively small with nine and eight

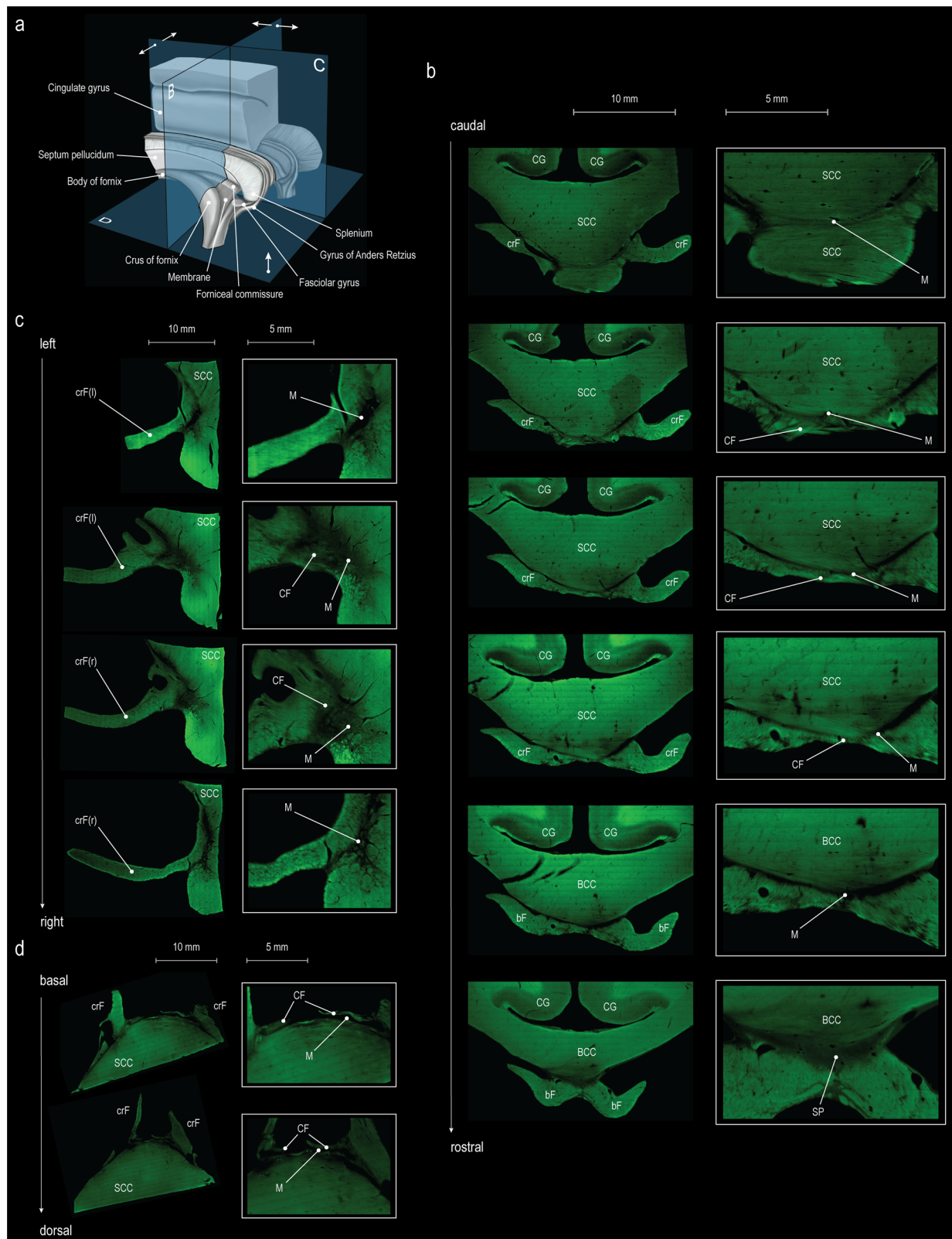

Fig. 6 Multiplanar histology of the psalterium. a Schematic illustration of the histological section planes: coronal (B), sagittal (C) and axial (D). **b-d** Floating sections stained for myelin (1:900 dilution, FluoroMyelin Green, F34651, Thermo Fisher Scientific, MA, US) and counterstained with Hoechst 33342 (1:2000 dilution, H3570, Invitrogen, Carlsbad, CA): **b** Coronal sections from caudal to rostral. BCC body of the corpus callosum, bF body of the fornix, CF commissura fornicis, CG cingulate gyrus, crF crus fornicis, M connective tissue membrane, SCC splenium of the corpus callosum, SP septum pellucidum. **c** Sagittal sections from left to right. **d** Axial sections from basal to dorsal.

specimens, respectively. While we believe that this sample size is sufficient for a general anatomical characterization, it did not allow any conclusions concerning the interindividual variability of this structure. This is further limited by the fact that the specimens were completely anonymized for legal reasons. Although neurological diseases were excluded prior to body donation, this prevented any conclusions regarding possible associations between demographic factors and the anatomy of the fornical commissure. Second, our study lacks a morphometric analysis of the dorsoventral extent of the fornical commissure and the psalterium. Reasons which rendered a macroscopic morphometric analysis inadmissible were the small dorsoventral extent of the structures bordering macroscopic measurement accuracy and the high variance of their extent along the rostrocaudal axis. And third, while we opted for a high resolution (HCP 7 T) in vivo analysis of the fornical commissure, future studies might benefit from using submillimeter resolution dataset to reinvestigate the fornix. The emergence of new datasets that combine postmortem and in vivo measurements might be a promising avenue toward mapping discreet anatomical structures^{62,63}.

Methods

This study was approved by the local ethical review board of the Canton of Zurich, Switzerland (KEK ZH 2016-00957).

Nomenclature. As outlined above, the nomenclature of the structure examined in this study is complex for historical reasons. We used the descriptive terms *psalterium* and *fornical commissure*. The psalterium was defined as a triangular subsplenial membrane extending between the crura fornica. The term fornical commissure was reserved for interfornical fiber tracts. We chose to adhere to this nomenclature as the term dorsal hippocampal commissure can be considered misleading given the absence of fibers originating from the hippocampus proper in NHP and the absence of an identifiable ventral hippocampal commissure in humans.

Imaging datasets. Structural connectome data were downloaded from <http://www.bcblab.com/BCB/OpenData.html>. This publicly available dataset was derived from the diffusion-weighted imaging dataset of 178 participants acquired at 7 Tesla by the Human Connectome Project Team (<http://www.humanconnectome.org/>)⁶⁴. The Human Connectome Project 7 Tesla data is a high-field high-resolution dataset that is unique in its resolution to investigate connective anatomy in the living human brain at 1 mm isotropic. Demographic cohort data are shown in Table 2. The scanning parameters have been described previously^{64,65}. In brief, each diffusion-weighted imaging consisted of a total of 132 near-axial slices acquired with an acceleration factor of 3⁶⁶, isotropic (1.05 mm³) resolution and coverage of the whole head with a TE of 71.2 ms and with a TR of 7000 ms. At each slice location, diffusion-weighted images were acquired with 65 uniformly distributed gradients in multiple Q-space shells⁶⁷ and 6 images with no diffusion gradient applied. This acquisition was repeated four times with a b-value of 1000 and 2000 s/mm² in pairs with anterior-to-posterior and posterior-to-anterior phase-encoding directions. The default Human Connectome Project preprocessing pipeline (v3.19.0)⁶⁸ was applied to the data⁶⁹. The susceptibility-induced off-resonance field was estimated from pairs of images with diffusion gradient applied with distortions going in opposite directions⁷⁰ and corrected for the whole diffusion-weighted dataset using TOPUP⁷¹. Subsequently, motion and geometrical distortion were corrected using the EDDY tool as implemented in FSL.

In vivo fiber dissection. We performed whole-brain deterministic tractography in the native diffusion-weighted imaging space using StarTrack (<https://www.mr-startrack.com>). A damped Richardson-Lucy algorithm was applied for spherical deconvolutions^{71,72}. A fixed fiber response corresponding to a shape factor of $\alpha = 1.5 \times 10^{-3} \text{ mm}^2 \text{ s}^{-1}$ was adopted, coupled with the geometric damping parameter of 8. Two hundred algorithm iterations were run. The absolute threshold was defined as three times the spherical fiber orientation distribution of a grey matter isotropic voxel and the relative threshold as 8% of the maximum amplitude of the fiber orientation distribution⁷³. A modified Euler algorithm⁷⁴ was used to perform the whole-brain streamline tractography, with an angle threshold of 35°, a step size of 0.5 mm and a minimum streamline length of 15 mm.

We co-registered the structural connectome data to the standard MNI 2 mm space using the following steps: first, whole-brain streamline tractography was converted into streamline density volumes where the intensities corresponded to the number of streamlines crossing each voxel. Second, a study-specific template of streamline density volumes was generated using the Greedy symmetric diffeomorphic normalization (GreedySyN) pipeline distributed with advanced normalization tools (ANTs)^{74,75}. This provided an average template of the streamline density volumes for all subjects. The template was then co-registered with a standard 2 mm MNI152 template using flirt as implemented in FSL. This step produced a streamline density template in the MNI152 space. Third, individual streamline density volumes were registered to the streamline density template in the MNI152 space template and the same transformation was applied to the individual whole-brain streamline tractography using the trackmath tool distributed with the software package Tract Querier⁷⁶ using ANTs GreedySyn. This step produced a whole-brain streamline tractography in the standard MNI152 space. Two examiners (KA, SJF) reviewed the alignment through visual inspection and ensured its match with the MNI152 template.

The fornix was dissected manually by two examiners (KA, SJF) in every individual dataset using Trackvis (www.trackvis.org). The placement of the regions of interest (ROIs) and regions of avoidance (ROAs) was guided by the high resolution T1-weighted image (Supplementary Fig. 1). We used an atlas³⁸ based single spherical ROI around the body of the fornix, which was extended around the crus fornica of each side, to avoid missing any commissural fibers. ROAs were defined for the corpus callosum and the anterior commissure, additional exclusion regions were placed anterior to the septum pellucidum and posterior to the splenium of the corpus callosum.

Percentage overlay maps. The resulting reconstructions were binarized and converted to fiber density maps to generate percentage overlay maps using an in-house matlab script (Matlab R2021b). Results were visualized with FSL (<https://fsl.fmrib.ox.ac.uk/fsl/fslwiki/FSLEyes>).

Cadaver specimens. 17 human brains were obtained from healthy body donations to the Anatomical Institute of the University of Zurich, Switzerland. In Switzerland, body donations are fully anonymized beyond the confirmation of the absence of any neurological pathology, therefore no demographic data were available for the human specimens. Sheep brains for comparative macroscopic and histological post mortem studies were derived from autopsy specimens at the Animal Hospital Zurich from previously healthy female Swiss Alpine sheep (age 2–4 years).

Multidirectional ex vivo fiber dissection. Nine brains were used for fiber dissection under the operating microscope. Brain preparation followed a modified version of the technique originally described by Joseph Klingler^{77,78}: in brief, the fresh specimens were fixed in a 5% formalin solution for at least 2 months. After fixation, the leptomeninges were removed under the operating microscope. This was followed by refrigeration for 7 days at a temperature of –10 to –15 °C. After thawing, the brains were dissected^{40,61,77,79}. The fiber dissection was performed from the superior and inferior aspect and from posterior in three specimens, respectively. Handmade soft wooden spatulas of various tip sizes, suction tips and microforceps were used to peel away the fibers. Specimen storage between different dissection steps was performed in 5% formalin solution at 5 °C.

Morphometry of the psalterium. The length and the width of the psalterium were measured in the nine brain specimens used for fiber dissection under the operating microscope using a surgical caliper. The length (l) of the psalterium was measured from the unification of the crura fornica to form the body of the fornix to the splenium of the corpus callosum. The width was defined as the distance between the right and left attachment of the crura fornica to the splenium of the corpus callosum. A morphometric analysis of the thickness (dorsoventral extent) of the fornical commissure or the psalterium was not attempted, given the small dorsoventral extent of the structures bordering macroscopic measurement accuracy and the high variance of their extent along the rostrocaudal axis.

Multiplanar histological analysis. Eight formalin-fixed human brains and two sheep brains were used for histological analysis. Six human brains were cut through the splenium and caudal body of the corpus callosum into serial floating sections of 120 μm thickness with a mounting interval of 360 μm using a Vibratome (VT1000 S, Leica, Switzerland) oriented in the coronal (2x), sagittal (2x), and axial (2x) plane

Table 2 Demographics of the human connectome project 7 tesla dataset.

Age	Sex		Total
	F	M	
22–25	1	20	21
26–30	50	35	85
31–35	56	14	70
36	2	0	2
Total	109	69	178

Age bins and sex distribution in the Human Connectome Project (downloaded from <https://db.humanconnectome.org>).

(Fig. 6a). Given the already macroscopically evident fornical commissure, the sections in the sheep brain were oriented in the coronal plane only (2x). The floating sections were stained for myelin (1:900 dilution, FluoroMyelin Green, F34651, Thermo Fisher Scientific, MA, US) and counterstained with Hoechst 33342 (1:2000 dilution, H3570, Invitrogen, Carlsbad, CA, US) for 40 min at room temperature. After three washing steps for 20 min with phosphate buffered saline, the sections were mounted using ProLong Gold (Invitrogen, Carlsbad, CA, US). Two brains were used for coronally oriented paraffin sections of 8 µm thickness. Bielschowsky silver staining (Bielschowsky Silver Stain Kit, ab245877, abcam, Cambridge, UK) was performed for representative sections according to the manufacturer's protocol. In brief, the sections were deparaffinized, hydrated in distilled water, incubated for 15 min at 40 °C in a silver nitrate solution (20%), washed with distilled water in four changes, incubated for 10 min at 40 °C in ammoniacal silver solution, then placed into the developer solution for some seconds until tissue sections took on a yellow/brown hue, followed by a placement in ammonia water for 30 s, four washing steps with distilled water, incubation for 2 min in sodium thiosulfate solution (5%), dehydration, and mounting with Permount medium (SP15, Thermo Fisher Scientific, MA, US). Whole-slide scans of the histological sections were produced by merging single images obtained with a Zeiss Observer Z1 microscope coupled to a motorized stage (Carl Zeiss AG, Feldbach, Switzerland) at 10x magnification.

Reporting summary. Further information on research design is available in the Nature Research Reporting Summary linked to this article.

Data availability

The tractography data (Package X) is freely available as a preprocessed dataset from <http://www.bcblab.com/BCB/OpenData.html>. Individual dissections and the percentage overlay map of the fornices are available from <https://neurovault.org/collections/12108/>. A 3D model of the fornix is available for digital exploration and 3D printing at <https://www.thingiverse.com/stepforkel/designs>.

Received: 21 December 2021; Accepted: 7 July 2022;

Published online: 25 July 2022

References

- Ariens-Kappers, C. U., Huber, G. C. & Crosby, E. C. The Comparative Anatomy of the Nervous System, Including Man. Hafner, New York (1936).
- Gloor, P., Salanova, V., Olivier, A. & Quesney, L. F. The human dorsal hippocampal commissure. An anatomically identifiable and functional pathway. *Brain* **116**, 1249–1273 (1993).
- Lamantia, A. S. & Rakic, P. Cytological and quantitative characteristics of four cerebral commissures in the rhesus monkey. *J. Comp. Neurol.* **291**, 520–537 (1990).
- Thiebaut de Schotten, M., Dell'Acqua, F., Valabregue, R. & Catani, M. Monkey to human comparative anatomy of the frontal lobe association tracts. *Cortex* **48**, 82–96 (2012).
- Barrett, R. L. C. et al. Differences in frontal network anatomy across primate species. *J. Neurosci.* **40**, 2094–2107 (2020).
- Ferrier, D. The croonian lectures on cerebral localisation. *BMJ* **1**, 1349–1355 (1890).
- Smith, G. E. A preliminary communication upon the cerebral commissures of the mammalia, with special reference to the monotremata and marsupialia. *J. Anat.* **71**, 528–543 (1937).
- Villiger, E. & Piersol, G. A. "The brain and spinal cord." a manual for the study of the morphology and fibre tracts of the central nervous system. *Am. J. Med. Sci.* **146**, 908 (1913).
- Baehr, M., Frotscher, M. & Duus, P. Duus' topical diagnosis in neurology: anatomy, physiology, signs, symptoms. *Thieme* (2005).
- Scarabino, T. & Salvolini, U. Atlas of morphology and functional anatomy of the brain. *Sprinter Nature* (2006).
- Cajal, S. R. Y. & Ramón y Cajal, S. Histologie du système nerveux de l'homme & des vertébrés. *Paris, Maloine* (1909).
- Raisman, G., Cowan, W. M. & Powell, T. P. S. The extrinsic afferent, commissural and association fibres of the hippocampus. *Brain* **88**, 963–996 (1965).
- Shiple, M. T. The topographical and laminar organization of the presubiculum's projection to the ipsi- and contralateral entorhinal cortex in the guinea pig. *J. Comp. Neurol.* **160**, 127–145 (1975).
- Swanson, L. W. & Cowan, W. M. The connections of the septal region in the rat. *J. Comp. Neurol.* **186**, 621–655 (1979).
- Blackstad, T. W. Commissural connections of the hippocampal region in the rat, with special reference to their mode of termination. *J. Comp. Neurol.* **105**, 417–537 (1956).
- Lorente de N6, R. Studies on the structure of the cerebral cortex. II. Continuation of the study of the ammonic system. *J. für. Psychologie und Neurologie* **46**, 113–177 (1934).
- y Cajal, S. R. & Kraft, L. M. Studies on the cerebral cortex-limbic structures. *Lloyd-Luke* (1955).
- Van Hoesen, G. W. & Pandya, D. N. Some connections of the entorhinal (area 28) and perirhinal (area 35) cortices of the rhesus monkey. I. Temporal lobe afferents. *Brain Res.* **95**, 1–24 (1975).
- Van Hoesen, G. W., Pandya, D. N. & Butters, N. Some connections of the entorhinal (area 28) and perirhinal (area 35) cortices of the rhesus monkey. II. Frontal lobe afferents. *Brain Res.* **95**, 25–38 (1975).
- Van Hoesen, G. W. & Pandya, D. N. Some connections of the entorhinal (area 28) and perirhinal (area 35) cortices of the rhesus monkey. III. Efferent connections. *Brain Res.* **95**, 39–59 (1975).
- Amaral, D. G., Insausti, R. & Cowan, W. M. The commissural connections of the monkey hippocampal formation. *J. Comp. Neurol.* **224**, 307–336 (1984).
- Demeter, S., Rosene, D. L. & Van Hoesen, G. W. Interhemispheric pathways of the hippocampal formation, presubiculum, and entorhinal and posterior parahippocampal cortices in the rhesus monkey: the structure and organization of the hippocampal commissures. *J. Comp. Neurol.* **233**, 30–47 (1985).
- Demeter, S., Rosene, D. L. & Van Hoesen, G. W. Fields of origin and pathways of the interhemispheric commissures in the temporal lobe of macaques. *J. Comp. Neurol.* **302**, 29–53 (1990).
- Wang, M. L., Wilson, C. L., Babb, T. L. & Crandall, P. H. Functional connections in the human limbic system. in *Neurosci. Abstr.* **7**, 82 (1981).
- Wilson, C. L. A comparative view of local and interhemispheric limbic pathways in humans: an evoked potential analysis. *Fundam. Mechan. Human Brain Funct.* 27–36 (1987).
- Wilson, C. L. et al. Functional connections in the human temporal lobe. II. Evidence for a loss of functional linkage between contralateral limbic structures. *Exp. Brain Res.* **85**, 174–187 (1991).
- Shah, A., Jhawar, S. S. & Goel, A. Analysis of the anatomy of the Papez circuit and adjoining limbic system by fiber dissection techniques. *J. Clin. Neurosci.* **19**, 289–298 (2012).
- Destrieux, C., Bourry, D. & Velut, S. Surgical anatomy of the hippocampus. *Neurochirurgie* **59**, 149–158 (2013).
- Tubbs, R. S. et al. The enigmatic psalterium: a review and anatomic study with relevance to callosotomy procedures. *Neurosurgery* **11**, 322–328 (2015).
- Güngör, A. et al. The white matter tracts of the cerebrum in ventricular surgery and hydrocephalus. *J. Neurosurg.* **126**, 945–971 (2017).
- Colnat-Coulbois, S. et al. Tractography of the amygdala and hippocampus: anatomical study and application to selective amygdalohippocampectomy. *J. Neurosurg.* **113**, 1135–1143 (2010).
- Yeo, S. S., Seo, J. P., Kwon, Y. H. & Jang, S. H. Precommissural fornix in the human brain: a diffusion tensor tractography study. *Yonsei Med. J.* **54**, 315–320 (2013).
- Postans, M. et al. Interindividual variation in fornix microstructure and macrostructure is related to visual discrimination accuracy for scenes but not faces. *J. Neurosci.* **34**, 12121–12126 (2014).
- Sboto-Frankenstein, U. N. et al. Symmetry of the fornix using diffusion tensor imaging. *J. Magn. Reson. Imaging* **40**, 929–936 (2014).
- Wei, P.-H. et al. In vivo visualization of connections among revised Papez circuit hubs using full q-space diffusion spectrum imaging tractography. *Neuroscience* **357**, 400–410 (2017).
- Yağmurlu, K. et al. Anterior interhemispheric transsplenic approach to pineal region tumors: anatomical study and illustrative case. *J. Neurosurg.* **128**, 182–192 (2018).
- Postans, M. et al. Uncovering a role for the dorsal hippocampal commissure in recognition memory. *Cereb. Cortex* **30**, 1001–1015 (2020).
- Catani, M. & Thiebaut de Schotten, M. A diffusion tensor imaging tractography atlas for virtual in vivo dissections. *Cortex* **44**, 1105–1132 (2008).
- Tomasch, J. The human posterior commissure. *J. Comp. Neurol.* **124**, 43–50 (1965).
- Türe, U., Gazi Yaşargil, M., Friedman, A. H. & Al-Mefty, O. Fiber dissection technique: lateral aspect of the brain. *Neurosurgery* **47**, 417–427 (2000).
- Serra, C. et al. A white matter fiber microdissection study of the anterior perforated substance and the basal forebrain: a gateway to the basal ganglia? *Oper. Neurosurg. (Hagerstown)* **17**, 311–320 (2019).
- De Schotten, M. T. et al. A lateralized brain network for visuo-spatial attention. *Nat. Precedings* **1**, 1 (2011).
- Catani, M. et al. Short parietal lobe connections of the human and monkey brain. *Cortex* **97**, 339–357 (2017).
- Palmini, A. L., Gloor, P. & Jones-Gotman, M. Pure amnesic seizures in temporal lobe epilepsy. Definition, clinical symptomatology and functional anatomical considerations. *Brain* **115**, 749–769 (1992).
- Barkovich, A. J. Anomalies of the corpus callosum and cortical malformations. In: Disorders of neuronal migration. *London, UK: Mac Keith Press.* 83–103 (2003).

46. Suárez, R., Gobijs, I. & Richards, L. J. Evolution and development of interhemispheric connections in the vertebrate forebrain. *Front. Hum. Neurosci.* **8**, 497 (2014).
47. Govaert, P. & de Vries, L. S. An atlas of neonatal brain sonography. *John Wiley & Sons* (2010).
48. Wilson, D. H., Culver, C., Waddington, M. & Gazzaniga, M. Disconnection of the cerebral hemispheres. An alternative to hemispherectomy for the control of intractable seizures. *Neurology* **25**, 1149–1153 (1975).
49. Wilson, D. H., Reeves, A. G. & Gazzaniga, M. S. “Central” commissurotomy for intractable generalized epilepsy: series two. *Neurology* **32**, 687–697 (1982).
50. Harbaugh, R. E., Wilson, D. H., Reeves, A. G. & Gazzaniga, M. S. Forebrain commissurotomy for epilepsy. *Acta Neurochirurgica* **68**, 263–275 (1983).
51. Hirsch, E., Snead, O. C., Vergnes, M. & Gilles, F. Corpus callosotomy in the lithium-pilocarpine model of seizures and status epilepticus. *Epilepsy Res* **11**, 183–191 (1992).
52. Lieb, J. P. & Babb, T. L. Interhemispheric propagation time of human hippocampal seizures: ii. relationship to pathology and cell density. *Epilepsia* **27**, 294–300 (1986).
53. Lieb, J. P., Hoque, K., Skomer, C. E. & Song, X. W. Inter-hemispheric propagation of human mesial temporal lobe seizures: a coherence/phase analysis. *Electroencephalogr. Clin. Neurophysiol.* **67**, 101–119 (1987).
54. VanLandingham, K. E. & Lothman, E. W. Self-sustaining limbic status epilepticus: II. Role of hippocampal commissures in metabolic responses. *Neurology* **41**, 1950–1950 (1991).
55. Wilson, C. L., Isokawa-Akesson, M., Wang, M. L., Babb, T. L. & Jnr, J. E. Lack of functional evidence for a human hippocampal commissure. *Electroencephalogr. Clin. Neurophysiol.* **61**, S54–S55 (1985).
56. Lacruz, M. E., García Seoane, J. J., Valentin, A., Selway, R. & Alarcón, G. Frontal and temporal functional connections of the living human brain. *Eur. J. Neurosci.* **26**, 1357–1370 (2007).
57. Spencer, S. S., Marks, D., Katz, A., Kim, J. & Spencer, D. D. Anatomic correlates of interhippocampal seizure propagation time. *Epilepsia* **33**, 862–873 (1992).
58. Spencer, S. S., Williamson, P. D., Spencer, D. D. & Mattson, R. H. Human hippocampal seizure spread studied by depth and subdural recording: the hippocampal commissure. *Epilepsia* **28**, 479–489 (1987).
59. Phelps, E. A., Hirst, W. & Gazzaniga, M. S. Deficits in recall following partial and complete commissurotomy. *Cereb. Cortex* **1**, 492–498 (1991).
60. Moss, M., Mahut, H. & Zola-Morgan, S. Concurrent discrimination learning of monkeys after hippocampal, entorhinal, or fornix lesions. *J. Neurosci.* **1**, 227–240 (1981).
61. Klingler, J. & Gloor, P. The connections of the amygdala and of the anterior temporal cortex in the human brain. *J. Comp. Neurol.* **115**, 333–369 (1960).
62. Tendler, B. C. et al. The Digital Brain Bank: an open access platform for post-mortem datasets. *eLife* **11**, e73153 (2022).
63. Amunts, K. et al. BigBrain: an ultrahigh-resolution 3D human brain model. *Science* **340**, 1472–1475 (2013).
64. Vu, A. T. et al. High resolution whole brain diffusion imaging at 7T for the Human Connectome Project. *Neuroimage* **122**, 318–331 (2015).
65. Nozais, V., Forkel, S. J., Foulon, C., Petit, L., & de Schotten, M.T. Functionnectome as a framework to analyse the contribution of brain circuits to fMRI. *Commun. Biol.* **4**, 1035 (2021).
66. Moeller, S. et al. Multiband multislice GE-EPI at 7 tesla, with 16-fold acceleration using partial parallel imaging with application to high spatial and temporal whole-brain fMRI. *Magn. Reson. Med.* **63**, 1144–1153 (2010).
67. Caruyer, E., Lenglet, C., Sapiro, G. & Deriche, R. Design of multishell sampling schemes with uniform coverage in diffusion MRI. *Magn. Reson. Med.* **69**, 1534–1540 (2013).
68. Glasser, M. F. et al. The minimal preprocessing pipelines for the Human Connectome Project. *Neuroimage* **80**, 105–124 (2013).
69. Sotiropoulos, S. N. et al. Advances in diffusion MRI acquisition and processing in the Human Connectome Project. *Neuroimage* **80**, 125–143 (2013).
70. Andersson, J. L. R., Skare, S. & Ashburner, J. How to correct susceptibility distortions in spin-echo echo-planar images: application to diffusion tensor imaging. *Neuroimage* **20**, 870–888 (2003).
71. Smith, S. M. et al. Advances in functional and structural MR image analysis and implementation as FSL. *Neuroimage* **23**, 208–219 (2004).
72. Dell’acqua, F. et al. A modified damped Richardson-Lucy algorithm to reduce isotropic background effects in spherical deconvolution. *Neuroimage* **49**, 1446–1458 (2010).
73. Thiebaut de Schotten, M. et al. A lateralized brain network for visuospatial attention. *Nat. Neurosci.* **14**, 1245–1246 (2011).
74. Dell’Acqua, F., Simmons, A., Williams, S. C. R. & Catani, M. Can spherical deconvolution provide more information than fiber orientations? Hindrance modulated orientational anisotropy, a true-tract specific index to characterize white matter diffusion. *Hum. Brain Mapp.* **34**, 2464–2483 (2013).
75. Avants, B. B. et al. A reproducible evaluation of ANTs similarity metric performance in brain image registration. *Neuroimage* **54**, 2033–2044 (2011).
76. Wassermann, D. et al. The white matter query language: a novel approach for describing human white matter anatomy. *Brain Struct. Funct.* **221**, 4705–4721 (2016).
77. Klingler, J. Erleichterung der makroskopischen Präparation des Gehirns durch den Gefrierprozess. *Schweiz. Arch. Neurol. Psychiatr.* **36**, 247–256 (1935).
78. Dziedzic, T. A., Balasa, A., Jeżewski, M. P., Michałowski, L. & Marchel, A. White matter dissection with the Klingler technique: a literature review. *Brain Struct. Funct.* **226**, 13–47 (2021).
79. Ludwig, E. & Klingler, J. Atlas humani cerebri. *Karger Publishers* (1956).

Acknowledgements

This study was supported by the Prof. Dr. med. Karl und Rena Theiler-Haag foundation (grant Nr.: F-86101-26-01), the Horizon2020 Marie Skłodowska-Curie program (SJF; Grant agreement No. 101028551), and the Donders Mohrmann Fellowship (SJF). Many thanks to Ahmad Beyh for discussions.

Author contributions

Conception and design of the study: K.A., S.J.F., N.K. Tractography: S.J.F., K.A. Ex vivo fiber dissection: N.K., C.S., K.A. Histological analyses: K.A., R.M.B., F.V., I.A., G.C. Analysis and/or interpretation of data: K.A., S.J.F., N.K. Drafting the manuscript: K.A., S.J.F. Review and revision of the manuscript: K.A., S.J.F., R.M.B., F.V., I.A., G.C., C.S., N.K. Approval of the version of the manuscript to be published: K.A., S.J.F., R.M.B., F.V., I.A., G.C., C.S., N.K.

Competing interests

The authors declare no competing interests.

Additional information

Supplementary information The online version contains supplementary material available at <https://doi.org/10.1038/s42003-022-03692-3>.

Correspondence and requests for materials should be addressed to Niklaus Krayenbühl.

Peer review information *Communications Biology* thanks Tomasz Dziedzic, Francesco Latini and the other anonymous reviewer(s) for their contribution to the peer review of this work. Primary Handling Editor: Luke R. Grinham.

Reprints and permission information is available at <http://www.nature.com/reprints>

Publisher’s note Springer Nature remains neutral with regard to jurisdictional claims in published maps and institutional affiliations.



Open Access This article is licensed under a Creative Commons Attribution 4.0 International License, which permits use, sharing, adaptation, distribution and reproduction in any medium or format, as long as you give appropriate credit to the original author(s) and the source, provide a link to the Creative Commons license, and indicate if changes were made. The images or other third party material in this article are included in the article’s Creative Commons license, unless indicated otherwise in a credit line to the material. If material is not included in the article’s Creative Commons license and your intended use is not permitted by statutory regulation or exceeds the permitted use, you will need to obtain permission directly from the copyright holder. To view a copy of this license, visit <http://creativecommons.org/licenses/by/4.0/>.

© The Author(s) 2022